

# **Inspection Report**



Customer ID: (b) (6), (b) (7)(C)
Certificate:

Site: 001 (b) (6), (b) (7)(C)

Type: ROUTINE INSPECTION

Date: 08-FEB-2017

2.40(b)(2) DIRECT REPEAT

#### ATTENDING VETERINARIAN AND ADEQUATE VETERINARY CARE (DEALERS AND EXHIBITORS).

There were four chinchillas with signs of health problems that were not being treated and need veterinary attention:

- -Black female eartag #33 had a red, hairless swelling under her chin.
- -White female's right eye (no ID, in enclosure C-5) was swollen shut, hairless around the eyelids.
- -Grey/silver female with eartag GROS 996 had a hairless swellings on the undersides of her bottom jaw.
- -White female with eartag GROS 302 had a hairless swelling under the left side of her chin.

#### Indirect Non-compliances:

There were three chinchillas with signs of health problems that were not being treated and need veterinary treatment:

- -A pink-white male's (no ID) right eyelids were red and had some dried discharge around it.
- -A black/silver female(GROS 95) was squinting in its right eye and had some discharge around it.
- -A grey/silver female (no ID) had excessively matted fur on its stomach; the hair mats were firm and crusted attached closely to the skin. Intervention from the attending veterinarian is needed to ensure removal of these mats is done without distressing this chinchilla.
- \*\*\*Untreated medical problems can worsen and cause pain in affected animals and can be contagious to other animals in the building. The veterinarian must be contacted to properly diagnose and treat each animal's health problem and the facility must follow the recommended treatment. Documentation of the diagnosis and treatment plan for animals must be available for APHIS officials for future inspections.

### 2.40(b)(3) DIRECT REPEAT

#### ATTENDING VETERINARIAN AND ADEQUATE VETERINARY CARE (DEALERS AND EXHIBITORS).

The facility had identified at least ten chinchillas and was treating their conditions, however seven chinchillas had problems that were pointed out by inspectors and haven't received treatment for their conditions due to not being noticed by the facility:

Prepared By:		
	WELCH SCOTT, VMO USDA, APHIS, Animal Care	<b>Date:</b> 09-FEB-2017
Title:	VETERINARY MEDICAL OFFICER 6046	
Received By:		
<b>Title:</b> 17-06893	(b) (6), (b) (7)(C)  OWNER	<b>Date:</b> 09-FEB-2017
17-06893	000021	





# **Inspection Report**

- -Black female eartag #33 had a red, hairless swelling under her chin.
- -White female's right eye (no ID, in enclosure C-5) was swollen shut, hairless around the eyelids.
- -Grey/silver female with eartag GROS 996 had a hairless swellings on the undersides of her bottom jaw.
- -White female with eartag GROS 302 had a hairless swelling under the left side of her chin.
- -A pink white male's (no ID) right eyelids were red and had some dried discharge around it.
- -A black/silver female(GROS 95) was squinting in its right eye and had some discharge around it.
- -A grey/silver female (no ID) had excessively matted fur on its stomach;

The facility must refine its method of routine daily observations to ensure any animal with a health problem is identified and treated promptly per the attending veterinarian's instructions.

3.125(a) CRITICAL REPEAT

#### **FACILITIES, GENERAL.**

The facility reports that all enclosures were checked for holes last week and we noted that some with holes were marked for repair and did not have animals in them, however six enclosures were noted to have holes with sharp points sticking into the enclosures. Some of the holes were large enough a chinchilla could potentially escape from the enclosure. In addition, the licensee informed us during inspection that a chinchilla was loose in the facility because it had bound against the enclosure door and sprung it open. Holes with sharp points could result in the chinchilla getting injured either from contact with the sharp points or from going through the holes. Enclosures must be maintained in good repair to prevent animal injury or escape.

Ιh	İS	inspect	ion	and	exit	inte	rview	were	conc	lucted	l with	the	licens	ee.
----	----	---------	-----	-----	------	------	-------	------	------	--------	--------	-----	--------	-----

End of report.

#### **Additional Inspectors**

Wilken Kevin, Animal Care Inspector

Prepared By:		
	WELCH SCOTT, VMO USDA, APHIS, Animal Care	<b>Date:</b> 09-FEB-2017
Title:	VETERINARY MEDICAL OFFICER 6046	
Received By:		
	(b) (6), (b) (7)(C)	
<b>Title:</b> 17-06893	OWNER 000022	<b>Date:</b> 09-FEB-2017



United States Department of Agriculture Animal and Plant Health Inspection Service Customer:

Inspection Date: 08-FEB-17

# **Animal Inspected at Last Inspection**

Site Inspection Cust No Cert No Site Name (6), (b) (7)(C)001 08-FEB-17

Count **Species** 000855 CHINCHILLA 000855 **Total** 



**Photographer: KEVIN WILKEN** Date and Time: 08-FEB-17 Inspection No: 2016082568096259

**Description:** View from the top of an enclosure showing a hole in the bottom with sharp points.

Certificate: Legal Name:
(b) (6), (b) (7)(C)



Inspection No: 2016082568096259

**Description:**View from the top of an enclosure with two holes in the floor that expose the animal to

Certificate:

Legal Name:

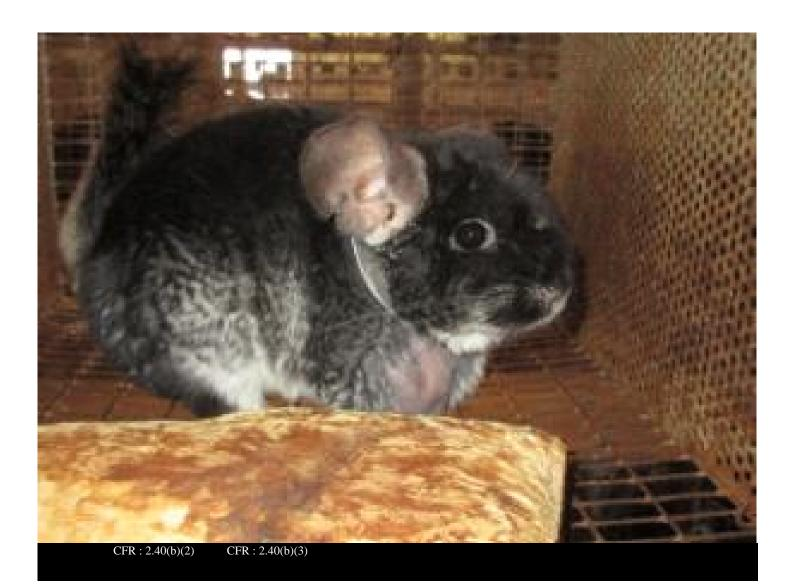

Inspection No: 2016082568096259

**Description:** Black female chinchilla (#33) with a red hairless swelling under her chin.

Certificate: (b) (6), (b) (7)(C Legal Name: (b) (6), (b) (7)(C)

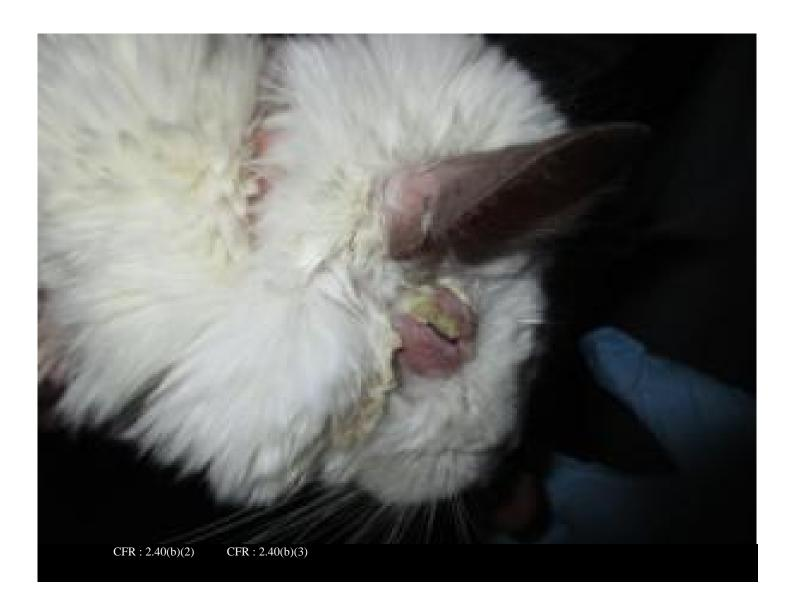

Date and Time: 08-FEB-17

Certificate Inspection No: 2016082568096259 **Legal Name:** 

**Description:** (b) (6), (b) (7)(C) White female chinchilla (cage card C-5) with its right eye swollen shut and hairless around its eyelids.

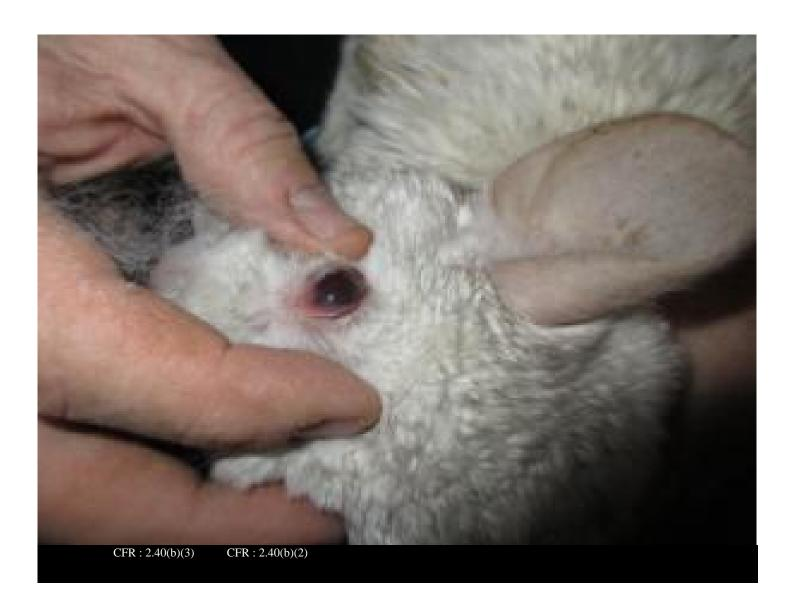

Date and Time: 08-FEB-17 Inspection No: 2016082568096259

**Description:**Pink-white male chinchilla (no ID). Eyelids of its left eye are reddened and had dried di



Inspection No: 2016082568096259

**Description:** A primary enclosure with a hole in the bottom. Note the sharp points.

Certificate: (b) (6), (b) (7)(0 Legal Name:



Date and Time: 08-FEB-17

Inspection No: 2016082568096259

**Description:**Close up of Grey/silver female (tag # GROS 996) with the hairless swelling on the unde

Certificate: Legal Name:

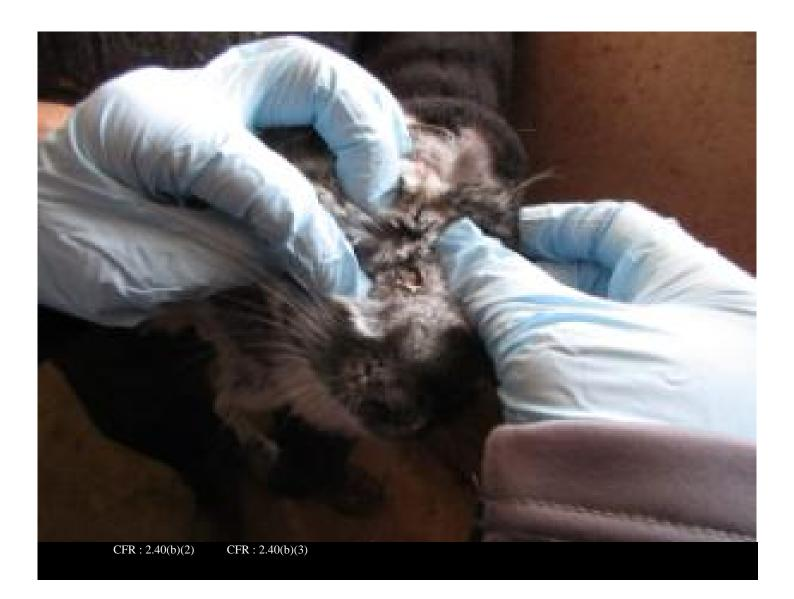

Date and Time: 08-FEB-17

Inspection No: 2016082568096259

**Description:**Black/silver female chinchilla (gross 95) squinting in its right eye and had some discharg

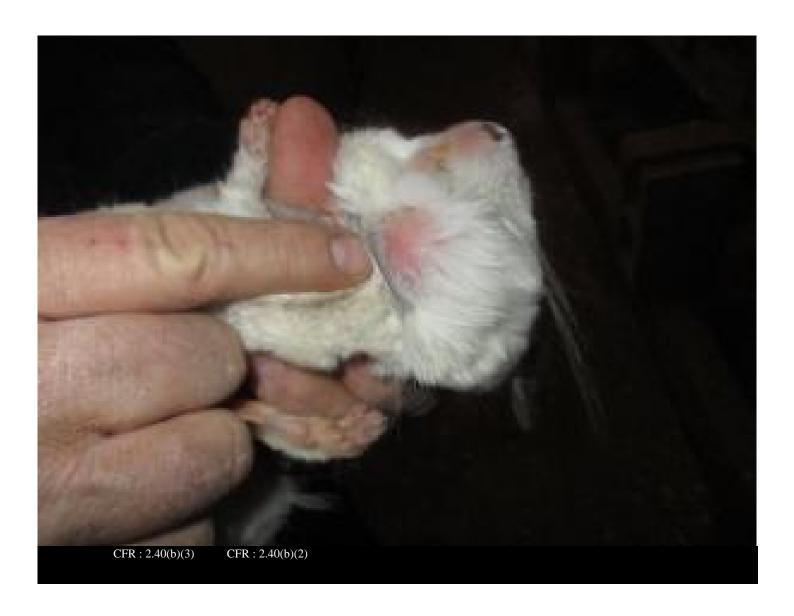

Date and Time: 08-FEB-17

Inspection No: 2016082568096259

**Description:** White female chinchilla (GROS 302) had a hairless swelling under the left side of her c

Certificate: Legal Name:

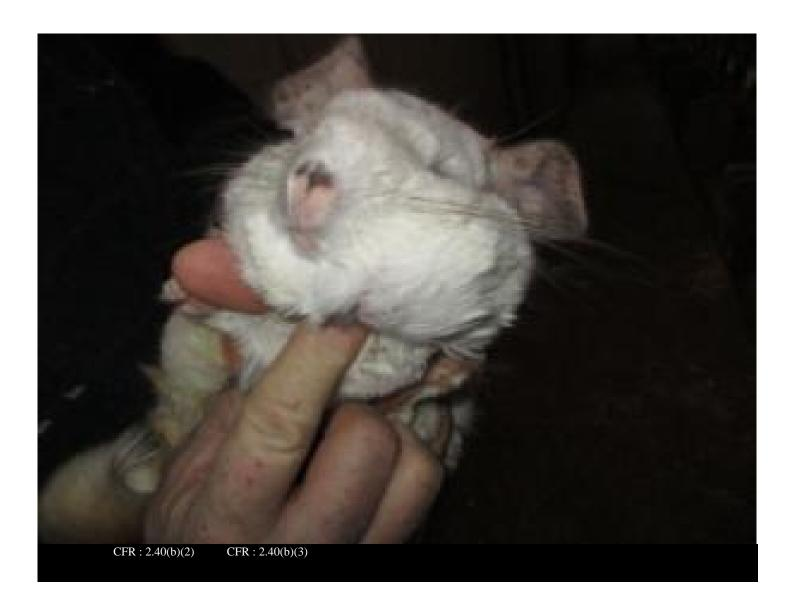

Date and Time: 08-FEB-17 Inspection No: 2016082568096259

Certificate: Legal Name:

**Description:**Additional view of white female chinchilla (GROS 302) with a hairless swelling under the left side of her chin.



Inspection No: 2016082568096259

Certificate: **Legal Name:** 

Description: (b) (6), (b) (7)(C)
View from the bottom of an enclosure with a hole, sharp points are underneath the chinchilla closest to camera in the top left of picture.



Inspection No: 2016082568096259

**Legal Name:** 

Certificate:

Description:

The underside of a grey/silver female chinchilla (no id, housed in front room, North 2nd row) with fur matted in clumps.